

CLINICAL VIGNETTE

A Mechanical Complication of Acute Myocardial Infarction: Ventricular Septal Defect in an Inferior Wall ST-Elevation Myocardial Infarction

Nirmal Vijayavel, MD¹, Samuel Gordon, MD² and Sonia Shah, MD, FACC²

¹Division of General Internal Medicine, Harbor-UCLA Medical Center, Torrance, CA

²Division of Cardiology, Harbor-UCLA Medical Center, Torrance, CA

Introduction

Mechanical complications of acute myocardial infarction, such as ventricular septal defect, are a significant cause of mortality and should be suspected in patients who present with rapid hemodynamic deterioration and cardiogenic shock. Definitive management is procedural either through surgical or percutaneous repair. While the incidence of ventricular septal defect has decreased in the era of reperfusion, the ideal timing of procedural intervention has been debated. It is a balance between the risk of further deterioration versus higher procedural success by allowing fibrosis and stability of the myocardium. Mortality remains high even with procedural intervention and early recognition is key in initiating a management strategy.

Case Presentation

A 93-year-old male with a past medical history of a 5.5 cm abdominal aortic aneurysm status post endovascular stenting, presented by ambulance with acute onset chest and back pain which began at home. The patient was given aspirin in the field and an inferior wall ST-elevation myocardial infarction (STEMI) was confirmed on ECG upon arrival to the Emergency Department.

Initial vital signs were notable for systolic blood pressures in the 80s, a respiratory rate of 35, and oxygen saturation to 89 percent on room air. The patient was given supplemental oxygen, fluid boluses, and was started on a norepinephrine drip. Laboratory studies were notable for a troponin of 216 ng/ml, BNP of 496 pg/ml, and lactate of 6.5 mmol/L. The patient was taken to the cardiac catheterization lab.

Left heart catheterization was performed and a 100% occlusion of the proximal right coronary artery was found. The patient underwent successful balloon angioplasty with subsequent stenting resulting in TIMI II flow. Persistent hypotension occurred during the catheterization, requiring up-titration of norepinephrine and initiation of dopamine and epinephrine drips. The patient was transferred to the CCU for further care.

The following morning, a pansystolic murmur was heard throughout the precordium on auscultation. The degree of hypo-

tension and hypoxia was thought to be out of proportion to a pure inferior wall STEMI. An urgent transthoracic echocardiogram (TTE) was performed and demonstrated a large 2.5 cm ventricular septal defect (VSD) with a left to right shunt. Left ventricular systolic function was moderately reduced with akinesis of the inferior, inferolateral, and inferoseptal walls. The patient remained critically ill, and after a discussion with the team, a family decision was made to transition the patient to a comfort-based approach. The patient subsequently died after cardiopulmonary arrest later the same morning.

Discussion

VSD is a major complication of acute myocardial infarction (MI) due its high mortality rate. The incidence of post-infarction VSD has declined with the advent of early reperfusion, with an estimated incidence of 0.17-0.34 percent.¹⁻⁵ It has a bimodal timing, usually within the first 24 hours or 3-5 days post-MI. The pathogenesis differs depending on the timing. Without reperfusion of the myocardium, coagulation necrosis develops within 3 to 5 days, leading to thinning and disintegration of the tissue. Earlier ruptures tend to occur in infarcts with large intramural hematomas, leading to dissection of the myocardium.¹ Rapid clinical deterioration into refractory cardiogenic shock can occur within hours as in this case and is typically associated with a new systolic murmur. Besides free wall rupture, VSD has been shown to have the highest mortality rate among the complications of acute MI.^{6,7} Prompt recognition of a post-infarction VSD is critical, as it may lead to early surgical or percutaneous repair and implementation of measures for hemodynamic support such as an intra-aortic balloon pump (IABP).

Management of these patients can be complex though ultimately surgical intervention must always be the first consideration. An acute VSD initially leads to a left to right shunt with subsequent volume overload of the right ventricle, left atrium, and left ventricle.⁸ Supportive devices such as an intra-aortic balloon pump or percutaneous heart pump (Impella) can be used to augment cardiac output.⁹ Surgical techniques developed over the years include the Daggett technique of infarctectomy with direct patch placement of prosthetic

material between the RV and LV, or the David technique of infarct exclusion of patch placement sewn into the LV endocardium to exclude the VSD and infarct from the left ventricular cavity.⁹⁻¹¹ Percutaneous closure has also been found to be a viable alternative in the acute setting to definitive treatment or bridge to surgery.¹²

Surgical repair is the definitive treatment for a post-MI VSD, however optimal timing remains uncertain. The 2013 ACCF/AHA Guideline for the Management of ST-Elevation Myocardial Infarction states emergent surgical repair is necessary, even in hemodynamically stable patients due to the risk of sudden hemodynamic collapse from abrupt rupture site expansion.¹³ However, outcomes from the Society of Thoracic Surgeons National Database show lower operative mortality if the repair is greater than seven days from the index MI and the European Society of Cardiology advocates for a delayed surgical strategy so long as conservative measures are tolerated.^{14,15} Improved mortality with delayed repair has also been seen in percutaneous repair of VSD.¹⁶ The benefits of delayed repair are thought to be from allowing time for myocardial fibrosis and thereby avoiding closure of highly friable, actively necrotizing tissue. Survivor bias confounds the results since sicker patients whose hemodynamics do not tolerate conservative measures are more often taken to surgery early, and overall mortality may be higher in the medically managed group.⁵ Even with surgical repair, the high mortality

rate of post-MI VSD should prompt establishing realistic expectations and early discussion of goals of care especially if high-risk clinical features of advanced age, inotrope dependent cardiogenic shock, renal failure, unrevascularizable coronary artery disease, and large defect size are present.^{12,17}

Our patient had multiple risk factors for a poor outcome if post-infarction septal defect closure was offered, and it was valuable to determining the management approach when the family endorsed his wishes of no heroic measures.

Learning Points

Although the incidence of post-infarction ventricular septal defect has declined with reperfusion, it remains a significant cause of rapid hemodynamic deterioration and mortality.

Early recognition of mechanical complications such as a VSD, is crucial and the diagnosis should be suspected in patients in cardiogenic shock manifested with hypotension and/or hypoxia or a new systolic murmur on auscultation.

Despite being a long-recognized complication of acute myocardial infarction, optimal timing and approach to repair remains challenging and expectations should be conservative.

Figures

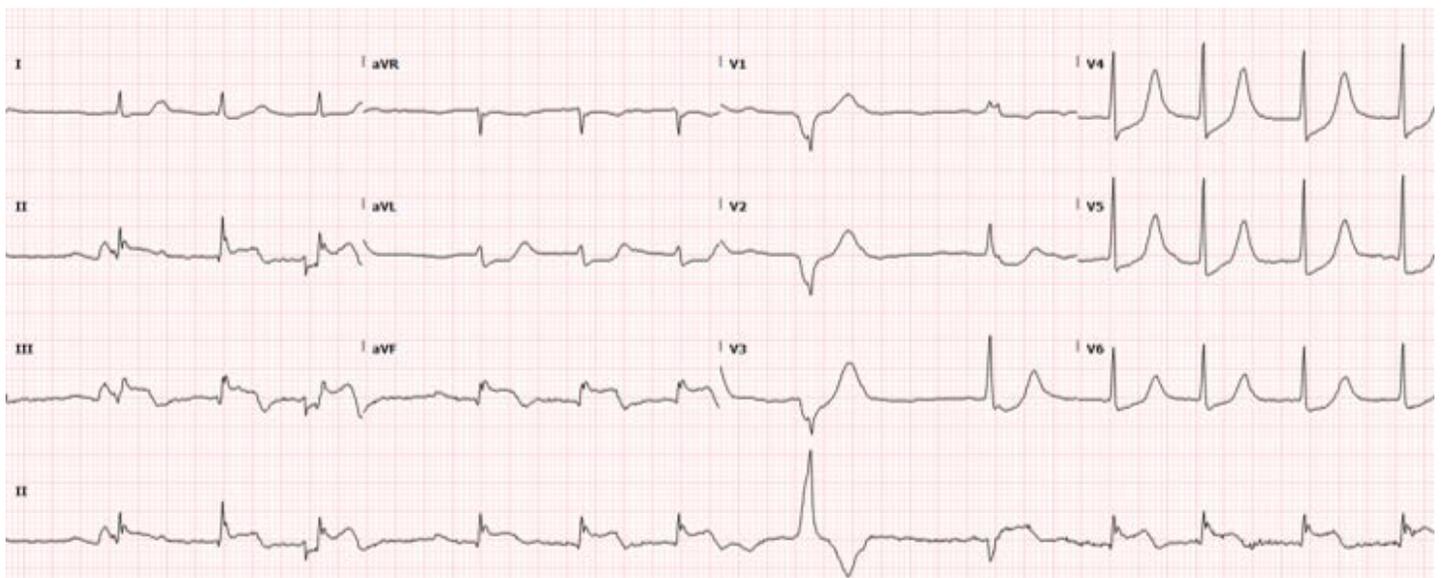

Figure 1 – ECG on arrival to the Emergency Department demonstrating atrial fibrillation with acute inferior myocardial infarction (leads II, III, aVF) and posterior wall involvement (leads V1-V3).

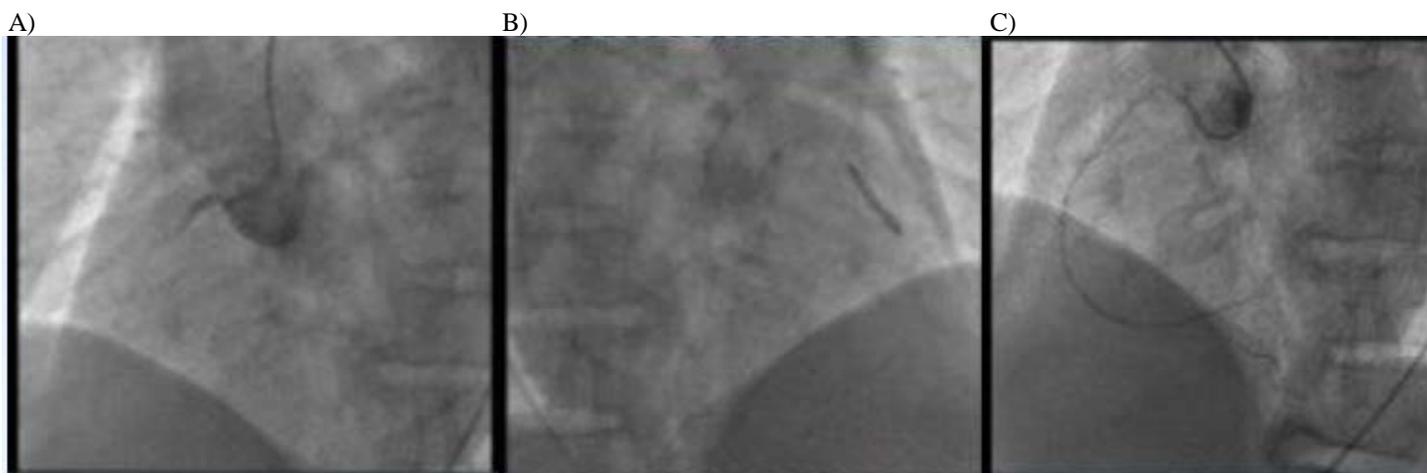

Figure 2 – Cardiac catheterization. A - 100% occlusion of the proximal right coronary artery. B – Drug eluting stent inflated in the proximal-to-middle segment. C – TIMI II flow after stent placement.

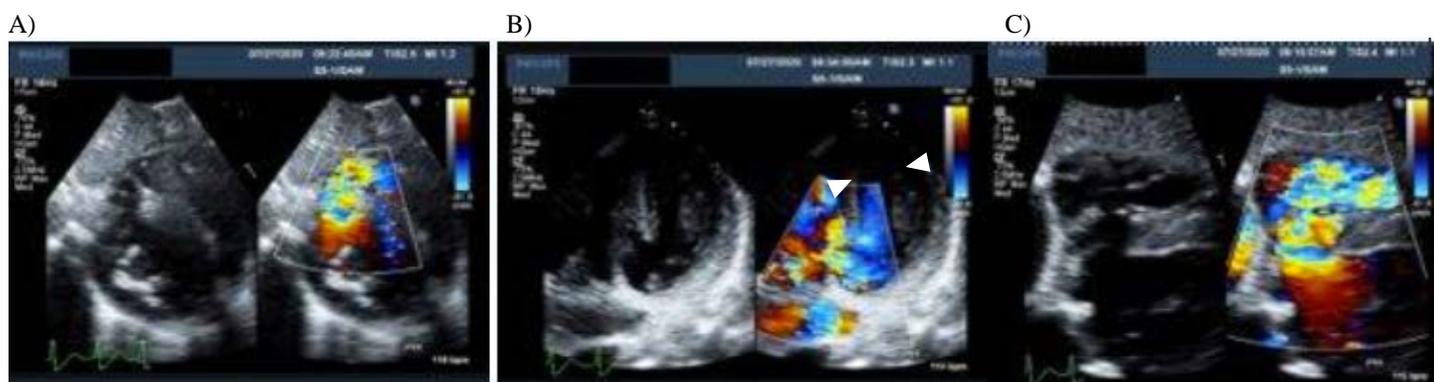

Figure 3 – Transthoracic Echocardiogram demonstrating a large VSD at the basal septal wall with left-to-right shunt during systole by color Doppler. A – Short axis view. B – Apical four chamber view. C – Subcostal view.

REFERENCES

1. **Birnbaum Y, Fishbein MC, Blanche C, Siegel RJ.** Ventricular septal rupture after acute myocardial infarction. *N Engl J Med.* 2002 Oct 31;347(18):1426-32. doi: 10.1056/NEJMra020228. PMID: 12409546.
2. **French JK, Hellkamp AS, Armstrong PW, Cohen E, Kleiman NS, O'Connor CM, Holmes DR, Hochman JS, Granger CB, Mahaffey KW.** Mechanical complications after percutaneous coronary intervention in ST-elevation myocardial infarction (from APEX-AMI). *Am J Cardiol.* 2010 Jan 1;105(1):59-63. doi: 10.1016/j.amjcard.2009.08.653. PMID: 20102891.
3. **López-Sendón J, Gurfinkel EP, Lopez de Sa E, Agnelli G, Gore JM, Steg PG, Eagle KA, Cantador JR, Fitzgerald G, Granger CB; Global Registry of Acute Coronary Events (GRACE) Investigators.** Factors related to heart rupture in acute coronary syndromes in the Global Registry of Acute Coronary Events. *Eur Heart J.* 2010 Jun;31(12):1449-56. doi: 10.1093/eurheartj/ehq061. Epub 2010 Mar 15. PMID: 20231153.
4. **Moreyra AE, Huang MS, Wilson AC, Deng Y, Cosgrove NM, Kostis JB; MIDAS Study Group (MIDAS 13).** Trends in incidence and mortality rates of ventricular septal rupture during acute myocardial infarction. *Am J Cardiol.* 2010 Oct 15;106(8):1095-100. doi: 10.1016/j.amjcard.2010.06.013. PMID: 20920645.
5. **Crenshaw BS, Granger CB, Birnbaum Y, Pieper KS, Morris DC, Kleiman NS, Vahanian A, Califf RM, Topol EJ.** Risk factors, angiographic patterns, and outcomes in patients with ventricular septal defect complicating acute myocardial infarction. GUSTO-I (Global Utilization of Streptokinase and TPA for Occluded Coronary Arteries) Trial Investigators. *Circulation.* 2000 Jan 4-11;101(1):27-32. doi: 10.1161/01.cir.101.1.27. PMID: 10618300.
6. **Yip HK, Wu CJ, Chang HW, Wang CP, Cheng CI, Chua S, Chen MC.** Cardiac rupture complicating acute myocardial infarction in the direct percutaneous coronary intervention reperfusion era. *Chest.* 2003 Aug;124(2):565-71. doi: 10.1378/chest.124.2.565. PMID: 12907544.
7. **Hochman JS, Buller CE, Sleeper LA, Boland J, Dzavik V, Sanborn TA, Godfrey E, White HD, Lim J, LeJemtel T.** Cardiogenic shock complicating acute myocardial infarction--etiologies, management and outcome: a report from the SHOCK Trial Registry. SHould we emergently revascularize Occluded Coronaries for cardiogenic shock?

- J Am Coll Cardiol.* 2000 Sep;36(3 Suppl A):1063-70. doi: 10.1016/s0735-1097(00)00879-2. PMID: 10985706.
8. **Gong FF, Vaitenas I, Malaisrie SC, Maganti K.** Mechanical Complications of Acute Myocardial Infarction: A Review. *JAMA Cardiol.* 2021 Mar 1;6(3):341-349. doi: 10.1001/jamacardio.2020.3690. PMID: 33295949.
 9. **Jones BM, Kapadia SR, Smedira NG, Robich M, Tuzcu EM, Menon V, Krishnaswamy A.** Ventricular septal rupture complicating acute myocardial infarction: a contemporary review. *Eur Heart J.* 2014 Aug 14;35(31):2060-8. doi: 10.1093/eurheartj/ehu248. Epub 2014 Jun 26. PMID: 24970335.
 10. **Daggett WM, Buckley MJ, Mundth ED, Sanders CA, Austen WG.** The role of infarctectomy in the surgical treatment of myocardial infarction. *Am Heart J.* 1972 Dec;84(6):723-6. doi: 10.1016/0002-8703(72)90063-4. PMID: 4669896.
 11. **David TE, Armstrong S.** Surgical repair of postinfarction ventricular septal defect by infarct exclusion. *Semin Thorac Cardiovasc Surg.* 1998 Apr;10(2):105-10. doi: 10.1016/s1043-0679(98)70003-6. PMID: 9620457.
 12. **Thiele H, Kaulfersch C, Daehner I, Schoenauer M, Eitel I, Borger M, Schuler G.** Immediate primary transcatheter closure of postinfarction ventricular septal defects. *Eur Heart J.* 2009 Jan;30(1):81-8. doi: 10.1093/eurheartj/ehn524. Epub 2008 Nov 25. PMID: 19036747.
 13. **O'Gara PT, Kushner FG, Ascheim DD, Casey DE Jr, Chung MK, de Lemos JA, Ettinger SM, Fang JC, Fesmire FM, Franklin BA, Granger CB, Krumholz HM, Linderbaum JA, Morrow DA, Newby LK, Ornato JP, Ou N, Radford MJ, Tamis-Holland JE, Tommaso CL, Tracy CM, Woo YJ, Zhao DX, Anderson JL, Jacobs AK, Halperin JL, Albert NM, Brindis RG, Creager MA, DeMets D, Guyton RA, Hochman JS, Kovacs RJ, Kushner FG, Ohman EM, Stevenson WG, Yancy CW; American College of Cardiology Foundation/American Heart Association Task Force on Practice Guidelines.** 2013 ACCF/AHA guideline for the management of ST-elevation myocardial infarction: a report of the American College of Cardiology Foundation/American Heart Association Task Force on Practice Guidelines. *Circulation.* 2013 Jan 29;127(4):e362-425. doi: 10.1161/CIR.0b013e3182742cf6. Epub 2012 Dec 17. Erratum in: *Circulation.* 2013 Dec 24;128(25):e481. PMID: 23247304.
 14. **Arnaoutakis GJ, Zhao Y, George TJ, Sciortino CM, McCarthy PM, Conte JV.** Surgical repair of ventricular septal defect after myocardial infarction: outcomes from the Society of Thoracic Surgeons National Database. *Ann Thorac Surg.* 2012 Aug;94(2):436-43; discussion 443-4. doi: 10.1016/j.athoracsur.2012.04.020. Epub 2012 May 23. PMID: 22626761; PMCID: PMC3608099.
 15. **Ibanez B, James S, Agewall S, Antunes MJ, Bucciarelli-Ducci C, Bueno H, Caforio ALP, Crea F, Goudevenos JA, Halvorsen S, Hindricks G, Kastrati A, Lenzen MJ, Prescott E, Roffi M, Valgimigli M, Varenhorst C, Vranckx P, Widimský P; ESC Scientific Document Group.** 2017 ESC Guidelines for the management of acute myocardial infarction in patients presenting with ST-segment elevation: The Task Force for the management of acute myocardial infarction in patients presenting with ST-segment elevation of the European Society of Cardiology (ESC). *Eur Heart J.* 2018 Jan 7;39(2):119-177. doi: 10.1093/eurheartj/ehx393. PMID: 28886621.
 16. **Schlotter F, de Waha S, Eitel I, Desch S, Fuernau G, Thiele H.** Interventional post-myocardial infarction ventricular septal defect closure: a systematic review of current evidence. *EuroIntervention.* 2016 May 17;12(1):94-102. doi: 10.4244/EIJV12I1A17. PMID: 27173869.
 17. **Calvert PA, Cockburn J, Wynne D, Ludman P, Rana BS, Northridge D, Mullen MJ, Malik I, Turner M, Khogali S, Veldtman GR, Been M, Butler R, Thomson J, Byrne J, MacCarthy P, Morrison L, Shapiro LM, Bridgewater B, de Giovanni J, Hildick-Smith D.** Percutaneous closure of postinfarction ventricular septal defect: in-hospital outcomes and long-term follow-up of UK experience. *Circulation.* 2014 Jun 10;129(23):2395-402. doi: 10.1161/CIRCULATIONAHA.113.005839. Epub 2014 Mar 25. PMID: 24668286.