

## CLINICAL VIGNETTE

# Late Onset Isolated Pulmonary Langerhans Cell Histiocytosis

Jessica Liao, MD and Mina Ma, MD

### *Case Presentation*

A 64-year-old male underwent a CT urogram for hematuria. Incidental findings included extensive groundglass opacities and centrilobular nodules of the lung. He denied chest pain, shortness of breath, fevers and chills, but he did report mild dyspnea on exertion. He had recently increased his exercise routine for weight loss purposes and initially thought dyspnea on exertion was secondary to deconditioning. His medical problems include hypertension, type 2 diabetes and paroxysmal atrial fibrillation. He smoked intermittently a half pack per day for 25 years. High resolution chest CT with contrast identified diffusely abnormal lung architecture with scattered interstitial reticulations, small nodules, and microcyst formations. Pulmonary function test showed no evidence of obstructive or restrictive ventilatory defect, but showed isolated reduction in diffusing capacity (55% predicted). He underwent left VATS procedure and lung wedge resection and lung biopsy which was positive for pulmonary Langerhans cell histiocytosis, confirmed by CD1a immunohistochemistry stain. Fungal and bacterial testing were negative. PET/CT showed no evidence of disease outside of the lung. Echocardiogram showed no evidence of pulmonary hypertension.

### *Discussion*

Langerhans Cell Histiocytosis (LCH) is a rare disease that primarily affects children from one to three years old. However, the mean age at diagnosis for adults is age 35 with only 10% being > 55 years of age. Incidence is higher in Caucasians of northern European descent. There is no increased risk of LCH disease in family members. 45% of patients with LCH will have multisystem disease (mostly commonly bone and skin involvement).<sup>1</sup> Of the 55% with single organ system disease, only 10% of those patients will have isolated lung involvement whereas 70% of the single organ LCH will involve the bone. Isolated pulmonary Langerhans histiocytosis is also referred to as eosinophilic granuloma of the lung or pulmonary histiocytosis X and is considered a non-neoplastic process. There is no occupational or geographic predisposition, but nearly all affected individuals have a history of current or prior cigarette smoking. The prevalence of pulmonary LCH is likely underestimated as many patients are asymptomatic, they may have spontaneous remission prior to diagnosis, and radiographic findings may be nonspecific in the advanced form and, therefore, may not be specifically identified as PLCH.<sup>2</sup>

### *Clinical Presentation*

Some patients with pulmonary LCH can go years without diagnosis, as they may have minimal to no symptoms. It is estimated that 20% of patients are diagnosed based on incidental imaging findings. Of the symptomatic patients, the most common symptoms are nonproductive cough, dyspnea, pleuritic chest pain, fatigue, weight loss and fever. Ten-20% of patients will present with spontaneous pneumothorax.<sup>3</sup> Because many pulmonary LCH patients have extensive smoking histories, the dyspnea and cough are attributed to smoking rather than LCH. Physical examination is often unremarkable. Routine laboratory studies are also unrevealing. Despite the name eosinophilic granuloma, the eosinophil count is normal in these patients. Pulmonary LCH patients are at a high risk for other thoracic complications including recurrent spontaneous pneumothorax (15-25% of patients), pulmonary hypertension, and hemoptysis. The development of pulmonary hypertension is associated with a poor prognosis with significant reduction in a patient's survival.<sup>4</sup>

**Diagnostic Studies** – The most sensitive diagnostic test is a high-resolution CT chest. Imaging will demonstrate interstitial fibrosis, multiple thick- and thin-walled cysts and cavitated nodules that frequently extend into the parenchyma of the lung surrounding the bronchovascular structures producing “stellate lesions” that are characteristic of the disease. Pulmonary LCH typically has a mid to upper lung predominance while sparing the costophrenic angles whereas idiopathic pulmonary fibrosis is predominantly in the lower lung zones.<sup>5</sup> Pulmonary function tests, including the total lung volume, may be completely normal. The most common functional abnormality (70-90%) is a disproportionately reduced diffusing capacity. As the disease progresses with more cystic components, airflow limitation and hyperinflation may develop. If the CT imaging is non-diagnostic, a combination of transbronchial lung biopsy and bronchoalveolar lavage (BAL) can be useful. Lung biopsies will demonstrate increased histiocyte markers CD1a, S100, and CD207 and will contain Birbeck granules (intracytoplasmic rod-shaped organelles with central striation). BAL is helpful for diagnosis when more than five percent of the BAL cells are CD1a positive and can help rule out infectious causes. BAL will often have a high macrophage count; however, it is considered a nonspecific finding as it reflects exposure to tobacco smoke.<sup>6</sup>

**Treatment** – Single system disease is rarely progressive and has a higher chance of spontaneous remission compared to multi-organ LCH. Most reports suggest five-year survival rates for

pulmonary LCH > 75%. Even with high survival rate, follow-up testing every three months in the first year after diagnosis may be helpful to identify patients more likely to have disease progression and relapse. Most patients with isolated pulmonary LCH require minimal to no treatment besides smoking cessation.<sup>7</sup> Oral corticosteroids and cytotoxic agents have not been helpful. Radiation therapy for bone lesions in multi-organ LCH patients can be helpful, but has no improvement in pulmonary LCH.<sup>8</sup> Case reports have shown that pulmonary hypertension associated with pulmonary LCH can be improved with advanced pulmonary hypertension therapies like sildenafil or bosentan.<sup>9</sup> However, in severe lung disease, lung transplant may be required. Unfortunately, recurrence of the condition in the transplanted lung may also occur.

### Patient Outcome

Patient stopped smoking immediately after diagnosis. Repeat CT chest imaging 1 year after smoking cessation showed improved lung architecture with faded interstitial reticulations and ground glass attenuations. His dyspnea on exertion resolved.

### Images

Image 1. High-resolution CT chest demonstrates diffuse interstitial reticulations, textured ground glass opacities with microcyst formation with upper lobe predominance and sparing of the posterior costophrenic angles.



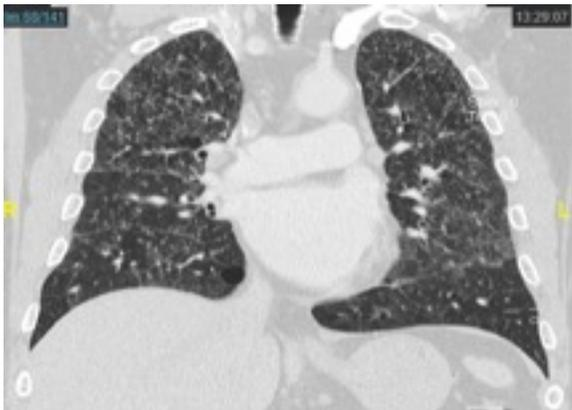

### REFERENCES

1. **Howarth DM, Gilchrist GS, Mullan BP, Wiseman GA, Edmonson JH, Schomberg PJ.** Langerhans cell histiocytosis: diagnosis, natural history, management, and outcome. *Cancer.* 1999 May 15;85(10):2278-90. PubMed PMID: 10326709
2. **Tazi A.** Adult pulmonary Langerhans' cell histiocytosis. *Eur Respir J.* 2006 Jun;27(6):1272-85. Review. PubMed PMID: 16772390.
3. **Tazi A, Soler P, Hance AJ.** Adult pulmonary Langerhans' cell histiocytosis. *Thorax.* 2000 May;55(5):405-16. Review. PubMed PMID: 10770823; PubMed Central PMCID: PMC1745752.
4. **Chaowalit N, Pellikka PA, Decker PA, Aubry MC, Krowka MJ, Ryu JH, Vassallo R.** Echocardiographic

and clinical characteristics of pulmonary hypertension complicating pulmonary Langerhans cell histiocytosis. *Mayo Clin Proc.* 2004 Oct;79(10):1269-75. PubMed PMID: 15473409.

5. **Brauner MW, Grenier P, Tijani K, Battesti JP, Valeyre D.** Pulmonary Langerhans cell histiocytosis: evolution of lesions on CT scans. *Radiology.* 1997 Aug;204(2):497-502. PubMed PMID: 9240543.
6. **Neumann MP, Frizzera G.** The coexistence of Langerhans' cell granulomatosis and malignant lymphoma may take different forms: report of seven cases with a review of the literature. *Hum Pathol.* 1986 Oct;17(10):1060-5. PubMed PMID: 3759063.
7. **Mogulkoc N, Veral A, Bishop PW, Bayindir U, Pickering CA, Egan JJ.** Pulmonary Langerhans' cell histiocytosis: radiologic resolution following smoking cessation. *Chest.* 1999 May;115(5):1452-5. PubMed PMID: 10334170.
8. **Schönfeld N, Frank W, Wenig S, Uhrmeister P, Allica E, Preussler H, Grassot A, Loddenkemper R.** Clinical and radiologic features, lung function and therapeutic results in pulmonary histiocytosis X. *Respiration.* 1993;60(1):38-44. PubMed PMID:8469818.
9. **May A, Kane G, Yi E, Frantz R, Vassallo R.** Dramatic and sustained responsiveness of pulmonary Langerhans cell histiocytosis-associated pulmonary hypertension to vasodilator therapy. *Respir Med Case Rep.* 2014 Nov 22;14:13-5. doi: 10.1016/j.rmcr.2014.11.005. eCollection 2015. PubMed PMID: 26029568; PubMed Central PMCID: PMC4356044.

Submitted August 25, 2017