

## BRIEF CLINICAL UPDATE

# T-DM1: Proof HER2 is a Target in Salivary Gland Cancers

Melissa J. Cohen, MD and Shahryar Ashouri, MD

Salivary gland cancers are rare tumors that arise in the head and neck region. The majority of tumors arise in the parotid gland (70%) and, of these, approximately 25% are malignant.<sup>1</sup> Salivary gland cancers are managed primarily with surgical resection and, if indicated by aggressive features on pathology, adjuvant radiation is recommended. Systemic therapy is generally reserved for locoregional recurrence and/or metastatic disease.<sup>1</sup> Although chemotherapy such as doxorubicin, cisplatin, 5-fluorouracil, paclitaxel, and navelbine have some activity in this disease, response rates are generally in the range of 15–30%, and short in duration.<sup>2-7</sup>

Because of their strong histological resemblance to invasive breast cancer, salivary gland cancers were evaluated for the presence of human epidermoid receptor-2 (HER2) on their cell surface. Approximately one-third of salivary gland carcinomas overexpress HER2.<sup>8-9</sup> Like its counterpart in breast cancer, HER2 overexpressed salivary gland cancers are high grade cancers with poor prognoses. These cancers tend to recur distally, with most common sites being lung, liver and bone.<sup>8-10</sup> Management of these cancers is based primarily on retrospective reviews of clinical experience.

All breast cancers are now surveyed for the presence of HER2 amplification and such cases frequently benefit from treatment with the humanized antibody trastuzumab. Similarly, HER2 overexpressed salivary gland cancers have demonstrated benefit from trastuzumab. A phase II trial of weekly trastuzumab in 14 patients with metastatic disease was the first to demonstrate the potential benefit of trastuzumab in salivary gland cancers.<sup>11</sup> One patient in this study with metastatic cancer received 40 cycles with a documented partial response. Two patients with previously progressive cancer had disease stabilization for 26 and 40 weeks. Overall there was low single agent activity. Thus, there have subsequently been many case reports demonstrating durable responses to trastuzumab-containing chemotherapy regimens in patients with HER2 overexpressed salivary gland tumors. Sharon et al reported a complete response in a patient with carcinoma ex-pleomorphic adenoma with multiple bone metastases treated with trastuzumab, capecitabine, and zoledronic acid. Nashed et al also reported a durable complete remission of a metastatic salivary duct cancer treated with a combination of docetaxel and trastuzumab. Similar results have been seen with trastuzumab in combination with platinum containing regimens as well.<sup>12-15</sup>

The largest case series to date demonstrated the efficacy of targeting HER2 in 13 patients including treatment in both the metastatic and adjuvant setting. Eight patients received trastuzumab in the adjuvant setting while 5 received trastuzumab in the palliative/metastatic setting. Adjuvant treatment consisted of taxotere carboplatin trastuzumab (TCH) concurrent with radiation for 6 weeks followed by 12 weeks of TCH followed by trastuzumab alone to complete one year. Five of the 8 had no evidence of disease more than 2 years from completion of therapy, all patients in the adjuvant group had stage IVA disease, 6 out of 8 of them had N2b disease. In the palliative/metastatic setting TCH was given every 3 weeks for 6 cycles followed by trastuzumab for variable time periods. Second line therapy was also given upon progression for some patients. In the metastatic/palliative setting all 5 patients had distant metastatic disease at the time they initiated TCH. All 5 of them demonstrated objective responses to TCH. One patient achieved a complete response and had no evidence of disease 52 months from initiation of therapy. The median duration of response was 18 months, with a range of 8-52 months.<sup>16</sup>

Subsequently, additional drugs have been developed to target the HER2 receptor and currently five therapies are approved in breast cancer: two antibodies- trastuzumab and pertuzumab), two small molecule kinase - lapatinib and neratinib and the antibody-drug conjugate ado-trastuzumab emtansine, also known as T-DM1.

Trastuzumab-Emtansine, otherwise known as Kadcyla or T-DM1, is an antibody-drug conjugate in which the monoclonal antibody trastuzumab is linked covalently to a potent microtubular inhibitor, emtansine. Emtansine is derived from Maytansine which was discovered in the 1970's as an extremely cytotoxic microtubule inhibitor. It was more potent than vincristine/vinblastine, but abandoned due to profound toxicities. Antibody-drug conjugates such as T-DM1 selectively direct drugs to tumor cells and minimize systemic toxicity. This specificity occurs because the molecule binds to the HER2 receptor and is internalized into the cell via endocytosis. Inside the cell, emtansine only separates from the antibody when it combines with the lysosome which degrades the covalent linker. This ensures targeted delivery of potent chemotherapy while minimizing systemic toxicity. T-DM1 is presently approved to treat HER2-positive metastatic breast cancer that has recurred following treatment with Herceptin and a taxane.<sup>17,18</sup> Because of its promising results in HER2 positive metastatic breast cancer, and its relatively low side effect

profile, it is an attractive agent in other HER2-overexpressing cancers.

We report a 72 year-old Caucasian male with a history of malignant salivary gland cancer who received T-DM1 for metastatic salivary gland cancer who had a sustained response for over 11 months.

Our patient had a parotid mass for over 20 years that had been stable in size until he began having tingling sensation in his cheek. Examination revealed a 4 cm parotid mass on the left side without any enlarged lymphadenopathy in the neck. His facial nerve was neurologically intact. FNA results demonstrated malignant cells consistent with salivary duct carcinoma.

CT scan failed to demonstrate any evidence of metastatic disease. The patient underwent a left superficial and deep lobe parotidectomy with sternocleidomastoid rotation flap and left functional neck dissection. Pathology revealed high grade salivary duct adenocarcinoma measuring 2.2 cm in greatest dimension with focal extra parotid extension, extensive perineurial and lymphovascular invasion. One of 5 intra and peri-parotid lymph nodes were POSITIVE for metastatic salivary duct adenocarcinoma. No extra nodal extension was seen. In the left neck 5/29 lymph nodes were positive for metastatic salivary duct adenocarcinoma, again without extra nodal extension. The cancer was found to be HER2/neu 3+ by immunohistochemistry and FISH was positive with a copy number of 6.6 signals/cell.

### Treatment

The patient received adjuvant radiotherapy with chemotherapy sensitization with Carboplatin (AUC 2) weekly along with trastuzumab. Radiotherapy was delivered to the parotid tumor bed and right neck to a dose 6840 cGy. He tolerated chemotherapy and radiation well. He was followed expectantly with serial imaging and continued to receive trastuzumab on a 3 weekly basis to complete 1 year.

Approximately 6 months later on surveillance imaging a new liver lesion was identified measuring 1.5 cm was seen on the lateral aspect of the right hepatic lobe. No other sites of metastatic disease was seen. A biopsy confirmed metastatic salivary gland cancer that was her2+. FISH was positive with average her2 copy number of 11.5 signals/cell.

He then received treatment with chemotherapy using taxotere, carboplatin and trastuzumab for 4/6 cycles and trastuzumab was continued. Chemotherapy was complicated by neutropenic fever and patient declined further chemotherapy. Follow-up imaging at 3 months showed the lesion had decreased in size. He then received RFA to the solitary lesion and follow up PET/CT months later showed complete resolution of the right hepatic metastasis. Six months following his imaging demonstrated new growth at the posterior superior margin of the ablation zone. This area received repeat radio frequency ablation. The area of ablation improved with again, growth on

the margin of ablation defect. The patient was then referred to hepatobiliary surgery team for consideration of partial hepatectomy. He was considered a satisfactory candidate, as there remained no other focus of metastatic disease outside this right lobe liver lesion. Unfortunately, 6 months later surveillance imaging revealed resection of right lobe of the liver; however, diffuse hyper-metabolism at the area of resection was seen but additional two hyper-metabolic lesions within the lateral segment of the left lobe of the liver with metabolic activity. Lesions measured 2.3 and 2.7 cm in diameter, respectively. (See Figure 1) In addition, two adjacent hyper-metabolic lesions were present in the inferior aspect of the right lobe of the liver and measure 2.3 and 1.9 cm. In addition, a porta-caval node was hyper-metabolic and enlarged along with one other node. Because the surgery was complicated and the patient had deteriorated clinically, he was not an ideal candidate for cytotoxic chemotherapy. We requested authorization for T-DM1, which was approved by Medicare. Eight months following his liver surgery, he commenced treatment with TDM-1. He received a loading dose and then 3.6 mg/kg every 3 weeks for 20 cycles. The treatment was well tolerated with no thrombocytopenia. Repeat imaging after the 3rd cycle and demonstrated that the previous metabolic liver and peri-portal lesions virtually resolved. There was some slight activity in two out of the six hyper-metabolic areas. Repeat imaging every 3 months continued to show improvement in SUV activity in the resection cavity and resolution of the liver lesions. (See Figure 2) He maintained this response for over 1 year. Most recent imaging unfortunately has revealed progression.

Figure 1.

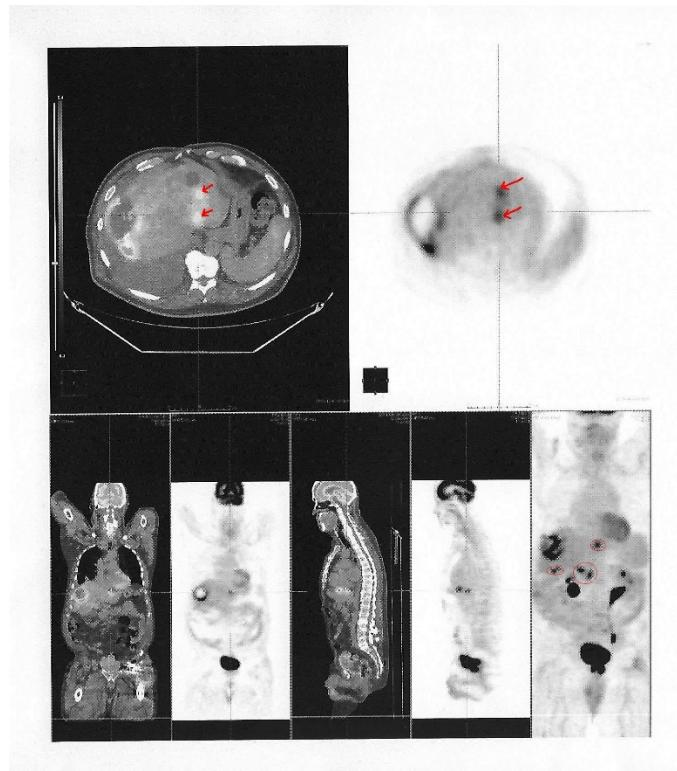

Figure 2.



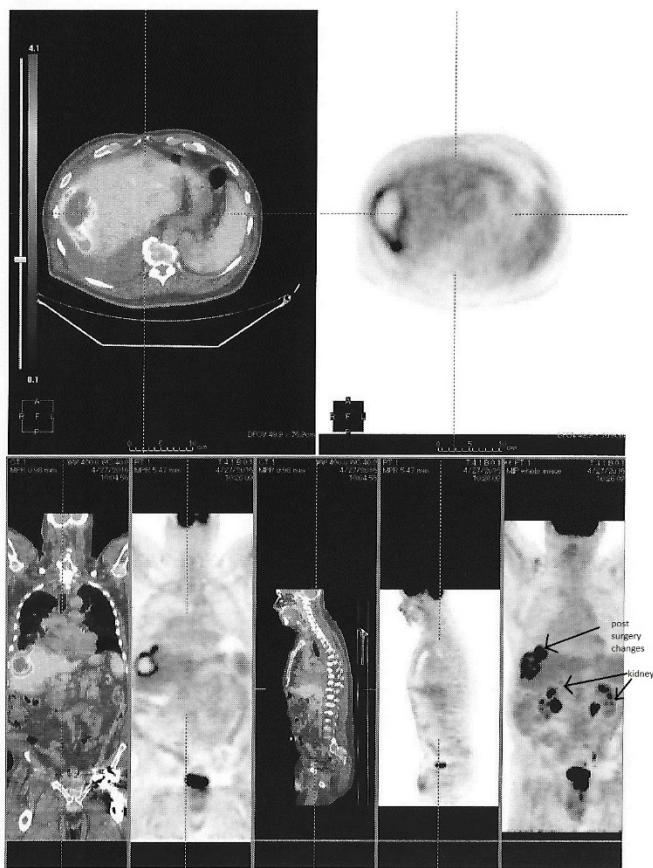

### Conclusion

Malignant salivary gland tumors are rare but highly aggressive cancers that tend to metastasize frequently. Standard treatment for these cancers consists of surgical resection with or without adjuvant radiation. The results of such treatment are disappointing with more than 2/3rds of patients dying with recurrent disease within 3 years. T-DM1 is associated with efficacy and improved safety compared with traditional chemotherapy in the second line setting of metastatic HER2 positive metastatic breast cancer.<sup>17-19</sup> Our case demonstrates the use of T-DM1 in HER2 overexpressing salivary gland cancer is both well tolerated and effective.

### REFERENCES

- Girish S, Gupta M, Wang B, Lu D, Krop IE, Vogel CL, Burris III HA, LoRusso PM, Yi JH, Saad O, Tong B, Chu YW, Holden S, Joshi A.** Clinical pharmacology of trastuzumab emtansine (T-DM1): an antibody-drug conjugate in development for the treatment of HER2-positive cancer. *Cancer Chemother Pharmacol.* 2012 May;69(5):1229-40. doi: 10.1007/s00280-011-1817-3. Epub 2012 Jan 20. PubMed PMID: 22271209; PubMed Central PMCID: PMC3337408.
- Spiro RH.** Management of malignant tumors of the salivary glands. *Oncology (Williston Park).* 1998 May;12(5):671-80; discussion 683. Review. PubMed PMID: 9597678.
- Creagan ET, Woods JE, Schutt AJ, O'Fallon JR.** Cyclophosphamide, adriamycin, and cis-diamminedichloroplatinum (II) in the treatment of advanced nonsquamous cell head and neck cancer. *Cancer.* 1983 Dec 1;52(11):2007-10. PubMed PMID: 6684986.
- Dreyfuss AI, Clark JR, Fallon BG, Posner MR, Norris CM Jr, Miller D.** Cyclophosphamide, doxorubicin, and cisplatin combination chemotherapy for advanced carcinomas of salivary gland origin. *Cancer.* 1987 Dec 15;60(12):2869-72. PubMed PMID: 2824016.
- Venook AP, Tseng A Jr, Meyers FJ, Silverberg I, Boles R, Fu KK, Jacobs CD.** Cisplatin, doxorubicin, and 5-fluorouracil chemotherapy for salivary gland malignancies: a pilot study of the Northern California Oncology Group. *J Clin Oncol.* 1987 Jun;5(6):951-5. PubMed PMID: 3585449.
- Airoldi M, Pedani F, Succo G, Gabriele AM, Ragona R, Marchionatti S, Bumma C.** Phase II randomized trial comparing vinorelbine versus vinorelbine plus cisplatin in patients with recurrent salivary gland malignancies. *Cancer.* 2001 Feb 1;91(3):541-7. PubMed PMID: 11169936.
- Jennings T, Li Y, Pinto H, Kies M, Mansour E, Foratsiere A.** Phase II trial of paclitaxel in advanced or metastatic salivary gland malignancies: an Eastern Cooperative Oncology Group Study. *Proc Am Soc Clin Oncol.* 2001;20:236a.
- Press MF, Pike MC, Hung G, Zhou JY, Ma Y, George J, Dietz-Band J, James W, Slamon DJ, Batsakis JG, et al.** Amplification and overexpression of HER-2/neu in carcinomas of the salivary gland: correlation with poor prognosis. *Cancer Res.* 1994 Nov 1;54(21):5675-82. PubMed PMID: 7522962.
- Giannoni C, el-Naggar AK, Ordoñez NG, Tu ZN, Austin J, Luna MA, Batsakis JG.** c-erbB-2/neu oncogene and Ki-67 analysis in the assessment of palatal salivary gland neoplasms. *Otolaryngol Head Neck Surg.* 1995 Mar;112(3):391-8. PubMed PMID: 7870438.
- Bradley PJ.** Distant metastases from salivary glands cancer. *ORL J Otorhinolaryngol Relat Spec.* 2001 Jul-Aug;63(4):233-42. Review. PubMed PMID: 11408820.
- Haddad R, Colevas AD, Krane JF, Cooper D, Glisson B, Amrein PC, Weeks L, Costello R, Posner M.** Herceptin in patients with advanced or metastatic salivary gland carcinomas. A phase II study. *Oral Oncol.* 2003 Oct;39(7):724-7. PubMed PMID: 12907212.
- Sharon E, Kelly RJ, Szabo E.** Sustained response of carcinoma ex pleomorphic adenoma treated with trastuzumab and capecitabine. *Head Neck Oncol.* 2010 May 26;2:12. doi: 10.1186/1758-3284-2-12. PubMed PMID: 20504363; PubMed Central PMCID: PMC2889991.
- Nashed M, Casasola RJ.** Biological therapy of salivary duct carcinoma. *J Laryngol Otol.* 2009 Feb;123(2):250-2. doi: 10.1017/S0022215108002314. Epub 2008 Apr 11. PubMed PMID: 18405406.

14. **Prat A, Parera M, Reyes V, Peralta S, Cedrés S, Andreu J, Huguet P, del Campo JM.** Successful treatment of pulmonary metastatic salivary ductal carcinoma with trastuzumab-based therapy. *Head Neck.* 2008 May;30(5):680-3. PubMed PMID:17972317.
15. **Thorpe LM, Schrock AB, Erlich RL, Miller VA, Knost J, Le-Lindquist N, Jujavarapu S, Ali SM, Liu JJ.** Significant and durable clinical benefit from trastuzumab in 2 patients with HER2-amplified salivary gland cancer and a review of the literature. *Head Neck.* 2017 Mar;39(3):E40-E44. doi: 10.1002/hed.24634. Epub 2016 Dec 22. PubMed PMID: 28006087.
16. **Limaye SA, Posner MR, Krane JF, Fonfria M, Lorch JH, Dillon DA, Shreenivas AV, Tishler RB, Haddad RI.** Trastuzumab for the treatment of salivary duct carcinoma. *Oncologist.* 2013;18(3):294-300. doi: 10.1634/theoncologist.2012-0369. Epub 2013 Feb 21. PubMed PMID: 23429737; PubMed Central PMCID: PMC3607526.
17. **Moghaddas A, Borhani A.** Whether HER2-positive non-breast cancers are candidates for treatment with Ado-trastuzumab emtansine? *J Res Pharm Pract.* 2016 Oct-Dec;5(4):227-233. Review. PubMed PMID: 27843957; PubMed Central PMCID: PMC5084478.
18. **Burris HA 3rd, Rugo HS, Vukelja SJ, Vogel CL, Borson RA, Limentani S, Tan-Chiu E, Krop IE, Michaelson RA, Girish S, Amler L, Zheng M, Chu YW, Klencke B, O'Shaughnessy JA.** Phase II study of the antibody drug conjugate trastuzumab-DM1 for the treatment of human epidermal growth factor receptor 2 (HER2)-positive breast cancer after prior HER2-directed therapy. *J Clin Oncol.* 2011 Feb 1;29(4):398-405. doi: 10.1200/JCO.2010.29.5865. Epub 2010 Dec 20. PubMed PMID: 21172893.
19. **Verma S, Miles D, Gianni L, Krop IE, Welslau M, Baselga J, Pegram M, Oh DY, Diéras V, Guardino E, Fang L, Lu MW, Olsen S, Blackwell K; EMILIA Study Group.** Trastuzumab emtansine for HER2-positive advanced breast cancer. *N Engl J Med.* 2012 Nov 8;367(19):1783-91. doi: 10.1056/NEJMoa1209124. Epub 2012 Oct 1. Erratum in: *N Engl J Med.* 2013 Jun 20;368(25):2442. PubMed PMID: 23020162; PubMed Central PMCID: PMC5125250.

Submitted June 18, 2017